OTOPLASTY TODAY: MAXIMAL BENEFIT WITH STATE-OF-THE-ART SURGERY

Alexander Berghaus and Thomas Braun review the available literature and discuss issues of best practice when undertaking otoplasty surgery





ALEXANDER BERGHAUS, MD, is Professor and Head, Department of Otorhinolaryngology, Head and Neck Surgery, Ludwig Maximilian University, Munich, Germany; THOMAS BRAUN, MD, is Resident, Department of Otorhinolaryngology, Head and Neck Surgery, Ludwig Maximilian University, Munich, Germany.

email: thomas.braun@med.unimuenchen.de

ABSTRACT

The variety of otoplasty techniques can be grouped into three basic concepts: cutting, scoring, and pure suture techniques. Not only can suture techniques effectively create the antihelical fold, correct the concha cavum and a protruding lobule, but they also have the lowest risk of undesired creases, edges, defects, or deformities that are difficult to correct. By using biocompatible suture material, complications are rare. Studies using validated tools show that successful otoplasty using suture techniques leads to a significant and long-lasting increase in the health-related quality of life of children and adults suffering from protruding ears. The authors have therefore relinquished any aggressive cutting and scoring techniques and avoid skin resections. If a revision is needed, the prospect for success is excellent owing to the preserved cartilage and skin.

ROMINENT EARS DO NOT HAVE ANY physiological disadvantages and are classified as only a minor auricular deformity. However, a number of studies show that the emotional stress caused by teasing owing to protruding ears leads to

a decline in the patient's health-related quality of life, loss of self-confidence, social avoidance, and poor school or job performance¹⁻³. Furthermore, attractive individuals are judged to be socially more desirable and are expected to have better prospects in both their social and professional lives⁴; accordingly, a negative evaluation of personal attractiveness in children is associated with dysphoria⁶. Therefore, as approximately 5% of the population suffer from prominent ears, otoplasty is the most common aesthetic surgery in children and adolescents^{6.7}.

KEYWORDS otoplasty, techniques, best practice, benefit, risks

A number of studies show that the emotional stress caused by teasing owing to protruding ears leads to a decline in the patient's health-related quality of life.

ARTICLE | BEST PRACTICE | PRIME

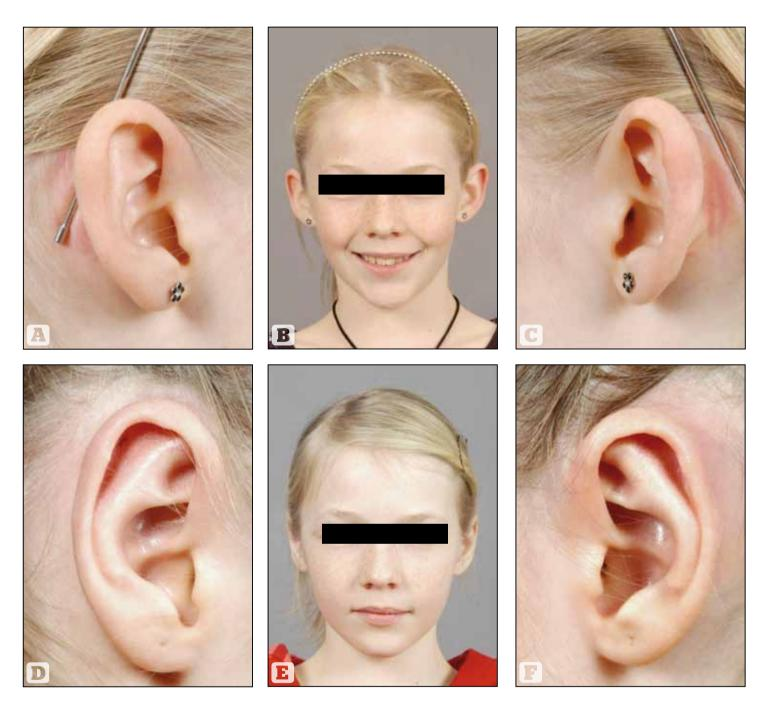

▷ Fortunately, otoplasty leads to huge increases in happiness, self-confidence and social experience, reduced psychological anxiety or depression, as well as the cessation of teasing and bullying in the majority of cases⁸⁺³. Studies using validated tools show that in nearly all patients, significant and long-lasting improvements in health-related quality of life are found when using suture techniques^{44,15}.

Innovative otoplasty surgeons

The American surgeon Edward Talbot Ely can be considered as the father of aesthetic otoplasty¹⁶. In 1881 he described the first otoplasty in the medical literature, closing with the words¹⁷:

Figure 1 An 11-year-old girl with protruding ears, preoperatively (A, B, C) and 5 months postoperatively (D, E, F). All corrections of the antihelix, concha cavum and the lobule were carried out using suture techniques only, and without any cartilage or skin resections I do not know whether this is a new operation for the deformity in question or not, but, if allowed to judge from a single case, I can highly recommend it.'

Ely's otoplasty was discussed in the local surgical society, and he was derided with the remark that he probably would be very busy in some years when all of his patients wanted him to bring their ears back into the old form.

Initially, the excision of postauricular skin played a significant role in otoplasty, although the famous German plastic surgeon Jacques Joseph combined this simple method with additional cartilage excisions¹⁸. Joseph, initially a bone surgeon, was expelled from \triangleright

▷ Berlin's Charité hospital when he started operating otoplasties.

It was to the merit of the Austrian Robert Gersuny, who pointed out the importance of the elastic restoring forces of the cartilage in 1903¹⁹. Subsequently, the first antihelical reconstructions were performed by the Americans Max Aaron Goldstein in 1908²⁰ and William H. Luckett in 1910²¹.

Since the 1950s, a number of ways in which to sculpt the cartilage of the protruding ear have been described. Based on the works of Oscar J. Becker²², John Marquis Converse described a procedure which included the cutting of the cartilage following the antihelix with subsequent shaping by sutures²³.

Scoring of the anterior cartilage surface in a longitudinal sense to strengthen the folding of the antihelix was published in 1963 by Vasant Chongchet²⁴ and Sten Stenström²⁵.

Concomitantly, with the propagation of the cutting and scoring techniques, Jack C. Mustardé rediscovered the folding of the antihelix only by sutures²⁶, a method already known to Hippolyte Morestin²⁷ and Luckett²¹ more than 50 years previously.

Although almost 100 techniques to operate on protruding ears have been published²⁸, today the variety of different otoplasty techniques can still be grouped into three basic concepts: cutting, scoring and pure suture techniques.

Otoplasty is more than folding the antihelix

The most frequent form of deviation leading to a protruding auricle is an insufficiently shaped or distinctive antihelix. In some cases, there is an additional hyperplasia of the conchal cavum, which is usually only a pseudo-hyperplasia owing to a missing antihelix, while a real hyperplasia is very rare. Also, a prominent lobule can pose an independent problem.

Correction of the concha cavum

Sickle-shaped resections of the lateral aspects of the concha cavum or even resections of large parts of the concha cartilage, are used in combination with the Converse technique, or as a separate procedure to correct a hyperplastic concha cavum.

However, this is unnecessary in most cases as only a pseudo-hyperplastic concha cavum is present with the main deformity being an underdeveloped antihelix. Only in rare cases of real hyperplasia, can a sparing resection be indicated. Usually, the cutting edges of the cartilage are subsequently sutured together.

Another method to flatten a protruding concha cavum is via cavum rotation (or conchal setback). This technique uses concha-mastoid sutures, thus bringing the antihelix edge closer to the skull. These sutures were described at the beginning of the 20th century by Morestin²⁷ and Goldstein²⁰, and popularised by David W. Furnas since 1968²⁹. Caution must be taken not to confine the external auditory canal.

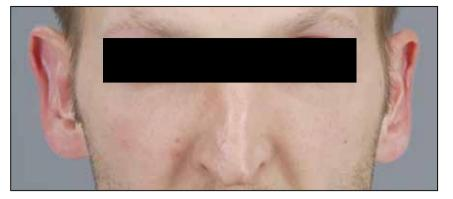

Figure 2 Aggressive cutting or scoring otoplasty techniques bury the risk of asymmetry and undesired edges or creases, which are difficult to correct and often cause an appearance which is more annoying than the preoperative state of protruding ears

Correction of the protruding lobule

A number of techniques are known to correct a protruding lobule, most of them using skin resections²⁸. An elegant and effective method was described by Ralf Siegert, who used a special mattress suture to fix the subcutaneous layer of the lobule to the concha cartilage³⁰.

Skin resection: is it really necessary?

From the early beginnings of otoplasty, it became routine to resect a more or less broad strip of skin in the course of the postauricular skin incision. This procedure is the result of the idea that an excess of skin will be present after otoplasty, and that the suture being under tension will help in approximating the auricle to the skull. Although it was recognised more than 100 years ago that corrections of the skin are of minor impact on the position of the auricle¹⁹, many surgeons continue to routinely resect skin when performing otoplasty. This is also surprising since it is well known that a skin suture under tension is a risk factor for the development of keloids, a dreaded complication of otoplasty³¹. Owing to excessive skin resection, an effacement of the postauricular sulcus can result, therefore hampering the wearing of spectacles or hearing aids.

Relinquishment of aggressive otoplasty techniques

In most cases, a surgeon will adopt the technique from his/her senior or teacher. This can lead to the passing down of methods from one generation of surgeons to the next, independent of their risks or effectiveness. It is important to consider that otoplasty is an aesthetic operation, which is predominantly performed in children, who must cope with the result for the rest of their lives. Therefore, possible complications of otoplastv are of paramount importance. While minor complications such as postoperative pain and hypersensitivity, relapse or asymmetry, thread granuloma, othematoma, or scar and small keloid formation, if handled adequately by the experienced surgeon, do not threaten the beneficial effect of otoplasty¹⁵, difficult or impossible to reverse complications must be taken seriously as auricular deformities after failed otoplasty often result in an appearance which is more striking and unfortunate ▷

Key points

Otoplasty using suture techniques is both safe and effective for correcting the antihelix, the concha cavum and the lobule. It leads to a long-lasting increase in patients' health-related quality of life The routine use of cutting or scoring techniques, as well as skin resections, seems out-dated owing to significant risks of severe deformities difficult or impossible to reverse A clear trend can be seen in otoplasty in favour of less aggressive operation techniques, which has also been made possible by the availability of modern biocompatible suture materials

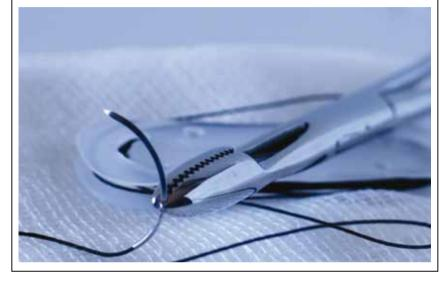

▷ than the preoperative state of protruding ears²² (*Figure 2*). Compared with all cutting or scoring techniques, the risk of undesired edges, defects, or deformities that are difficult to correct is lower with cartilage-sparing suture techniques^{7,33,34}. The authors therefore recommend otoplasty using suture techniques in particular. Any resection, incision or scoring of the

cartilage, as well as skin resection, should be avoided if possible, to reduce the risk of a postoperative auricular deformity that is difficult to correct.

State-of-the-art otoplasty using suture techniques

The authors invariably recommend performing suture techniques in their own patients, following the modern concepts of Mustardé²⁶, combined with concha-mastoid sutures and a rotation of the concha cavum²⁹. In cases of a protruding lobule, this deformity is also corrected

with a single suture³⁰. The authors access the cartilage via a postauricular incision in the area of the antihelical sulcus, and almost never excise the skin before closure.

Understandably, results of this technique are dependent on the optimal position of the sutures, as well as the long-term biocompatibility of the suture material. In the past, suture complications were named as a major disadvantage of the Mustardé technique³³. Suture material with low biocompatibility caused intolerance reactions with inflammation, and in some cases even abscess formation. Furthermore, some

Any resection, incision or scoring of the cartilage, as well as skin resection, should be avoided if possible, to reduce the risk of a postoperative auricular deformity that is difficult to correct.

surgeons did not recognise that the use of absorbable suture material is not indicated when performing otoplasty with the Mustardé technique. Owing to the elastic restoring forces of the cartilage, relapses were common.

Fortunately, technical advances have led to a huge decrease in problems with suture materials. The modern surgeon has access to suture material with long-term biocompatibility and good knotting characteristics, so thread granulomae and inflammations have become something of a rarity.

For these reasons, the authors have relinquished all aggressive cutting or scoring techniques and invariably use suture techniques, not just for folding of the antihelix. The good controllability of sutures when combined with intraoperative measurements of the distance of the auricle to the skull, according to Wodak³⁵, helps to achieve a symmetrical result. Only in very rare cases with extremely stiff cartilage or real hyperplasia of the cavum conchae, can careful scoring or cutting of the cartilage be necessary.

The widespread procedure to correct a large-looking concha cavum by cartilage resection, sutures and cavum rotation often leads to a narrow, long auricle, and in some cases, to severe deformities. As the same considerations with regard to the risks of aggressive procedures hold true as for the antihelix, the authors almost invariably correct the concha cavum with sutures between the cartilage and the periosteum of the mastoid. The contents of the postauricular groove (postauricular muscle and fibrofatty tissues) are removed beforehand to enhance the controllability and the approximating effect of the sutures. For these sutures the authors use long-term absorbable material and start antero-medially, followed by latero-dorsal sutures if necessary. Therefore, the external auditory

canal is not narrowed.

Surgical techniques using cartilage or postauricular skin resection to correct a protruding lobule often look promising in the schematic drawings of surgical textbooks, but are disappointing in practice. Fortunately, it has been shown that the lobule can be relocated in an approximated position with good controllability and long-term stability by a cleverly positioned suture³⁰. Basically, this suture is a modified Mustardé suture with the lateral fixation point the soft tissue of the

lobule or the helical cauda, rather than the helical rim. For this very effective suture, the authors use non-resorbable material.

For the further minimisation of risk, the authors avoid postauricular skin resections when performing otoplasty. The skin always smoothly attaches itself to the auricle in the postoperative course, so the postauricular sulcus maintains its typical depth. With this course of action, keloids have vanished from the spectrum of postoperative complications. If a revision is necessary, the prospect for success is excellent because of the preserved cartilage and skin.

In children, and also recently in adults, the authors \triangleright use a short-term resorbable intracutaneous suture for wound closure for maximum patient comfort, so that the patient is spared from the sometimes painful removal of sutures.

Swathe

Postoperatively, only a light swathe is necessary after otoplasty. The auricle can be covered with cotton, held by a light gauze bandage for a few days. To avoid trauma

of the recently operated auricle, such as twisting, the authors recommend wearing а headband during sleep for 2 weeks. In children especially, the swathe can have some protecting effect, but it is not intended to form the auricle. which is only achieved by adequate surgery. A bandage

L To avoid trauma of the recently operated auricle, such as twisting, the authors recommend wearing a headband during sleep for 2 weeks.

that is too compressing can put the final result at risk³⁶.

'Incisionless' otoplasty?

Even less surgical invasiveness is promised by the 'incisionless' otoplasty, as described by Michael H. Fritsch³⁷. The authors' own experiences with this method, which uses transcutaneously applied sutures with a subcutaneous course to form the auricle, are

heterogeneous and have only partially convinced us in favour of this procedure. Form and position of the concha cavum are much harder to control than when using an open technique. Furthermore, Fritsch recommends weakening the cartilage by repeated penetration with a hollow needle, which is again a rather aggressive treatment of the auricle. Therefore, the access via a postauricular incision,

> but without any skin resections. seems more favourable.

Conclusions

In recent years, a clear trend can be seen in otoplasty in favour of less aggressive operation techniques. which has also been made possible by the availability of modern biocompatible suture materials.

Declaration of interest None

Figure images 1 and 2 © A. Berghaus and T. Braun

References

- 1. Kapp-Simon KA, Simon DJ, Kristovich S. Self-perception, social skills, adjustment, and inhibition in young adolescent with craniofacial anomalies. Cleft Palate Craniofac J 1992; 29(4): 352-6
- Horlock N, Vögelin E, Bradbury ET, Grobbelaar AO, Gault DT. sychosocial outcome of patients after ear reconstruction: a trospective study of 62 patients. Ann Plast Surg 2005; 54(5): retrosp 517-24
- 3. Sheerin D, MacLeod M, Kusumakar V. Psychosocial
- adjustment in children with port-wine stains and prominent ears. J Am Acad Child Adolesc Psychiatry 1995; 34(12): 1637-47 4. Dion K, Berscheid E, Walster E. What is beautiful is good. J Pers Soc Psychol 1972; 24(3): 285-90
- 5. McCabe M, Marwit SJ. Depressive symptomatology, perceptions of attractiveness, and body image in children. J Child Psychol Psychiatry 1993; 34(7): 117-24 6. Adamson PA, Strecker HD. Otoplasty techniques. Facial Plast Surg 1995; 11(4): 284-300
- Kelley P, Hollier L, Stal S. Otoplasty: evaluation, technique, and review. J Craniofac Surg 2003; 14(5): 643-53
- 8. Bradbury ET, Hewison J, Timmons MJ. Psychological and social outcome of prominent ear correction in children. Br J Plast Surg 1992; 45(2): 97-100
- 9. Cooper-Hobson G, Jaffe W. The benefits of otoplasty for children: further evidence to satisfy the modern NHS. J Plast Reconstr Aesthet Surg 2009; 62(2): 190-4
- No. Klassen A, Jenkinson C, Fitzpatrick R, Goodacre T. Patients' health related quality of life before and after aesthetic surgery. Br J Plast Surg 1996; 49(7): 433-8
- 11. Sarwer DB, Pertschuk MJ, Wadden TA, Whitaker LA. Psychological investigations in cosmetic surgery: a look back and a look ahead. Plast Reconstr Surg 1998; 101(4): 1136-42 12. Sarwer DB, Wadden TA, Pertschuk MJ, Whitaker LA. The logy of cosmetic surgery: a review and

reconceptualization. Clin Psychol Rev 1998; 18(1): 1-22 13. Gasques JA, Pereira de Godoy JM, Cruz EM. Psychosocial effects of otoplasty in children with prominent ears. Aesthetic Plast Surg 2008; 32(6): 910-4

- 14. Schwentner I, Schmutzhard J, Deibl M, Sprinzl GM. Health-related quality of life outcome of adult otoplasty. J Craniofac Surg 2006; 17(4): 629-3 t patients after
- Distribution Chain (2000), 11(2), 2000, 11(2), 2000, 11(2), 2000, 11(2), 2000, 11(2), 2000, 11(2), 2000, 11(2),
- 16. Lam SM. Edward Talbot Ely: father of aesthetic otoplasty Arch Facial Plast Surg 2004; 6(1): 64
- 17. Ely ET. An operation for prominence of the auricle. Arch Otolaryngol 1881; 10: 97-9 18. Joseph J. Demonstration operierter Eselsohren. Verl Berl
- Med Ges 1896
- 19. Gersuny R. Über einige kosmetische Operationen. Wien Med Wochenschr 1903; 48: 2253-7 20. Goldstein MA. The cosmetic and plastic surgery of the ear.
- Laryngoscope 1908; 18: 826-51
- 21. Luckett WH. A new operation for prominent ears based on the anatomy of the deformity. Surg Gynecol Obstet 1910; 10: 635-7
- 22. Becker OJ. Surgical correction of the abnorma
- protruding ear. Arch Otolaryngol 1949; 50(5): 541-60 23. Converse JM, Nigro A, Wilson FA, Johnson N. A technique for surgical 15(5): 411-8 cal correction of lop ears. Plast Reconstr Surg 1955;
- 24. Chongchet V. A method of antihelix reconstruction. Br J Plast Surg 1963;16:268-72.

25. Stenström SJ. A "natural" technique for correction of congenitally prominent ears. Plast Reconstr Surg 1963: 32: 509-18

26. Mustarde JC. The correction of prominent ears using simple mattress sutures. Br J Plast Surg 1963; 16: 170-8 27. Morestin H. De la reposition et du plissement cosmétiques du pavillon de l'oreille. Rev d'orthopéd 1903; 4: 289

28. Weerda H. Surgery of the auricle. 2nd edn. Stuttgart/New York: Thieme, 2007

29. Furnas DW. Correction of prominent ears by conchamastoid sutures. Plast Reconstr Surg 1968; 42(3): 189-93

30. Siegert R. Correction of the lobule. Facial Plast Surg 2004; 20(4): 293-8

- 31. Limandjaja GC, Breugem CC, Mink van der Molen AB, Kon B. Complications of otoplasty: a literature review. J Plast Reconstr Aesthet Surg 2009; 62(1): 19-27
- 32. Berghaus A, Braun T, Hempel JM. Revision otoplasty -- how to manage the disastrous result. Arch Facial Plast Surg [in pressl
- 33. Adamson PA, McGraw BL, Tropper GJ. Otoplasty: critical review of clinical results. Laryngoscope 1991; 101(8): 883-8 34. Mandal A, Bahia H, Ahmad T, Stewart KJ. Comparison of
- cartilage scoring and cartilage sparing otoplasty--A study of 203 cases. J Plast Reconstr Aesthet Surg 2006; 59(11): 1170-6 35. Wodak E. Über die Stellung und Form der menschlichen Ohrmuschel. Arch Klin Exp Ohren Nasen Kehlkopfheilkd 1967; 188(2): 331-5.
- 36. Simo R, Jones NS. Head bandaging following otoplastyhow we do it. J Laryngol Otol 1994; 108(5): 410-2 37. Fritsch MH. Incisionless otoplasty. Laryngoscope 1995; 105(5 Pt 3 Suppl 70): 1-11